



JOURNAL OF CLINICAL CASE REPORTS AND

Case Report

DOI: 10.14302/issn.2641-5518.jcci-20-3166

Sustained Clinical Response of Pseudotumoral Lesion of the Central Nervous System in Behcet's Disease After Treatment with Infliximab. Case Report.

Joseph Bruno Bidin Brooks^{1,*}, Fábio César Prosdócimi², Rodrigo André Oliveira³, Guilherme Lopes da Silveira⁴

¹Joseph Bruno Bidin Brooks- Department of Structure and Function, UNIMES- Universidade Metropolitana de Santos, São Paulo, Brazil

²Fábio César Prosdócimi- Department of Structure and Function, UNIMES- Universidade Metropolitana de Santos, São Paulo, Brazil

³Rodrigo André Oliveira- Clínica Megalmagem- Santos, São Paulo, Brazil

¹Guilherme Lopes da Silveira- Clínica Megalmagem- Santos, São Paulo, Brazil

Introduction

Behcet's disease (BD) is a multisystem relapsing inflammatory immune-mediated disorder of unknown cause. The Central Nervous System can be affected involving parenchymal and/or vascular topography, such as brainstem, basal ganglia, thalamus, cortex and white matter, spinal cord and cranial nerves.Peripheral nervous system involvement is rare. The neurologic presentations are uncommon, around 10% of historical cases, may present as a primary manifestation or in systemic involvement and more prevalent in younger male patients. Neurobehcet is also associated with abnormalities in complementary exams, like in imaging studies, laboratory and cerebrospinal fluid analysis. [1-5]

Methods

The report of this case was submitted and approved by local ethics committee.

Case Presentation

The present case refers to a 49-year-old caucasian woman admitted to local hospital with a 3-month history of progressive holocranial headache, gait instability and diplopia. Her medical history included recurrent oral and genital ulcers, uveitis and erythema nodosum in both legs. Presence of a pathergy phenomenon and HLA-B51 were confirmed. Hematological and serum biochemistry tests were within normal-range values.

Family medical background was unremarkable. Brain T2-FLAIR magnetic resonance imaging (MRI) showed an expansive mass lesion at the left capsular nucleus region, with mesencephalic extension (Figure 1A). Cerebrospinal fluid analyses showed 15 cells, all of them lympho-monocytes, and protein of 45mg/dL (lumbar puncture). All other tests on spinal fluid were normal.

The patient was also referred to a neurosurgery department, where a brain biopsy was planned for

Corresponding author: Joseph Bruno Bidin Brooks, Universidade Metropolitana de Santos- UNIMES, Avenida Gen. Francisco Glicério 8, Santos, São Paulo, Brazil, 11045-002, Phone/Fax +55-13-3228-3400

Citation:Joseph Bruno Bidin Brooks, Fábio César Prosdócimi, Rodrigo André Oliveira, Guilherme Lopes da Silveira (2020) Sustained Clinical Response of Pseudotumoral Lesion of the Central Nervous System in Behcet's Disease After Treatment with Infliximab. Case Report.. Journal of Clinical Case reports and Images - 1(4):20-22. https://doi.org/10.14302/issn.2641-5518.jcci-20-3166

Keywords: Behcet disease, pseudotumoral lesion, central nervous system, infliximab, case report.

Received: Jan 06, 2020 Accepted: Feb 15, 2020 Published: Feb 17, 2020

Editor: Mona Hassan, Department of Human Anatomy and Embryology, Faculty of Medicine, Suez Canal University, Ismailia, Egypt.





diagnostic clarification. Meanwhile, the possible clinical diagnosis of BD was postulated and started treatment with 1 gram of methylprednisolone intravenously and for a period of 5 days with satisfactory results. Neurosurgery was then discarded. Therapeutic follow-up was instituted with azathioprine and after 2 months of due to abnormal liver treatment, function, anti-TNF-alpha (Infliximab) was was administered at 0, 2nd and 6th weeks and then every eight weeks; Despite cerebral atrophy, stable neurological evolution was found after 18 months of anti-TNF-alpha therapy (Figure 1B).

Discussion

Neurological involvement in occurs approximately 10% of BD patients and is characterized by an interval of 5 years since the onset of systemic and the neurological symptoms. Clinical and neuroimaging findings suggest parenchymal and extra-parenchymal inflammatory involvement. Pseudotumoral lesion of the Central Nervous System demonstrates inflammatory activity; Brain atrophy can coexist since the beginning of the inflammatory and demonstrates course neurodegeneration. [6] We reported a patient with BD associated with a pseudotumoral lesion of the Central Nervous System, a rare neurological involvement. The patient presented adverse effect to conventional

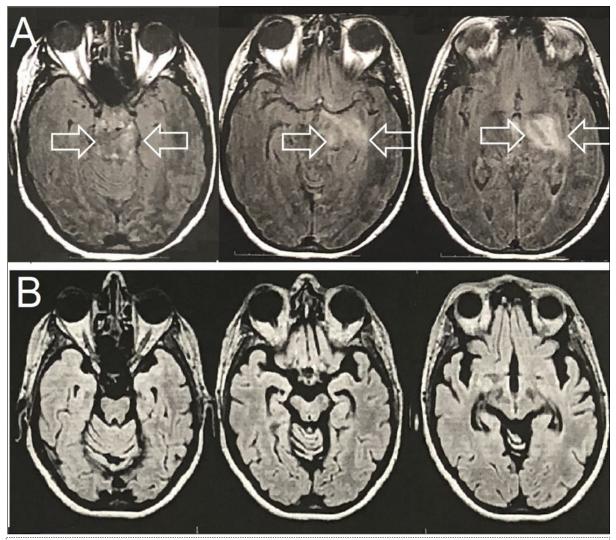

Figure 1. Brain Axial-FLAIR-MRI- (A) Expansive mass lesion with hyperintense signal in the left capsular nucleus region, with mesencephalic extension and enhancement by the paramagnetic agent (white arrows). (B) Complete improvement of the expansive mass lesion with the presence of brain atrophy.





immunosuppressive treatment, with azathioprine and had sustained clinical response with infliximab.

The present case highlights the difficulties in diagnosing BD, which may leave incorrect diagnosis and therapeutic delay.

Author Disclosures

The authors have declared that no conflict of interests exist.

References

- Behcet H. U"ber residivierende, aphto"se durch ein Virus verursachtes Geschwu"re am Mund, am Auge und an der Genitalien. Derm Wschr 1937;105: 1152–1157.
- 2. International StudyGroup for BehcetsDisease. Criteria for diagnosis of Behcets disease. Lancet 1990;335:1078–1080.
- 3. Akman-Demir G, Serdaroglu P, Tasci B. Clinical patterns of neurological involvement in Behcets disease: evaluation of 200 patients. The Neuro-Behcet Study Group. Brain 1999;122: 2171–2182.
- Borhani-Haghighi A, Kardeh B, Banerjee S, Yadollahikhales G, et al. Neuro-Behcet's disease: An update on diagnosis, differential diagnoses, and treatment. Mult Scler Relat Disord 2019; 23;39:101906.
- Toledo-Samaniego N, Galeano-Valle F, Ascanio-Palomares P, et al. Neurological manifestations of Behçet's disease: Study of 57 patients. Med Clin (Barc) 2020;19:30713-4.
- Siva A, Saip S. The spectrum of nervous system involvement in Behçet's syndrome and its differential diagnosis. J Neurol. 2009;256(4):513–29