

Open or Closed?

Tala Kassm¹, Dylan Freeman^{1,*}

¹Medical University of South Carolina Storm Eye Institute

Caption

74 year old male with a history of multiple retinal detachment repairs with silicone oil and subsequent Ahmed tube shunt placement for uncontrolled pressure now presents with recurrent uncontrolled pressure in the right eye (seen below).

Intraocular pressure is not controlled with maximum topical and oral medications. Is silicone oil blocking the tube? Would oil removal and tube flushing improve his eye pressure?



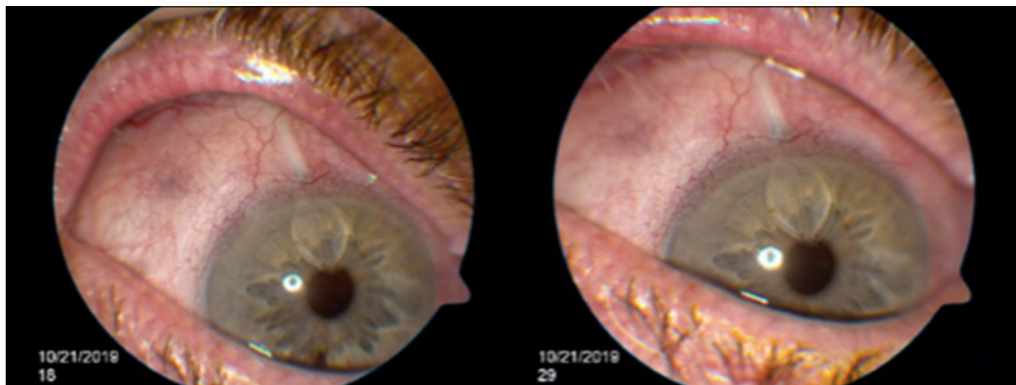

Corresponding author: Dylan Freeman, Medical University of South Carolina Storm Eye Institute, USA.
Email: freemady@musc.edu

Keywords: silicone oil, ahmed tube shunt, clog tube

Received: Dec 17, 2019

Accepted: Jan 05, 2020

Published: Jan 13, 2020