



JOURNAL OF NEUROLOGICAL RESEARCH AND THERAPY

ISSN NO: 2470-5020

Case Report

DOI: 10.14302/issn.2470-5020.jnrt-20-3596

Reversible Posterior Encephalopathy Syndrome and Related Factors: Clinical Cases Study

Abidé Talabewui^{1,3}, Damelan Kombate², Lillia Seddik-Sifaoui³, Komi Assogba¹, Kossivi Apetse¹, Koffi Agnon Balogou¹, Anne Cathérine Bachoud Levi³

¹University of Lomé, Neurology Department, 03 Po Box: 30284 - Lomé (Togo) ²University of Kara (Togo) ³Henri-Mondor Hospital, Neurology Department, 51 avenue du Maréchal de Lattre de Tassigny, 94000 Créteil - Paris – France

Abstract

Background: Reversible posterior encephalopathy syndrome (RPE) is a clinical and radiological entity characterized by the acute or subacute fitting of symptoms covering headache, vomiting, visual disturbances, seizures and impairment of consciousness. The pathophysiology of RPE syndrome is poorly described. RPE syndrome is characterized by a reversible cerebral edema of often posterior topography in magnetic resonance imagery (MRI).

Cases Presentation: We consider RPE syndrome four cases under various conditions that are known as airplane flight, hypertension, non-steroidal anti-inflammatory medication, pregnancy and oldness with several pathologies. The RPE was described with several symptoms like headaches, vomiting, focal motor deficit, paresthesia, seizures, disorders of consciousness and photophobia. The imagery findings were varying from cortical hypersignals in Flair sequences to edema of both cortex and sub cortex. The outcome was good with a complete regression of symptoms and imagery lesions.

Conclusion: The pathophysiological mechanism of RPE syndrome remains unknown. High blood pressure, renal failure and drugs (anti-depressants, NSAIDs, immunosuppressants) are the most etiological factors. The diagnosis is based on clinical arguments and brain MRI. The main location is posterior. The clinical outcome was good with all the patients in our study, no recurrence was noted.

Corresponding author: Damelan Kombate, University of Kara (Togo), Po box: 404 – Kara (Togo), Phone number: +22822251366/22255094, **Email**: <u>damelan03@gmail.com</u>

Citation: Abidé Talabewui, Damelan Kombate, Lillia Seddik-Sifaoui, Komi Assogba, Kossivi Apetse et al. (2020) Reversible Posterior Encephalopathy Syndrome and Related Factors: Clinical Cases Study. Journal of Neurological Research And Therapy - 3(2):22-27. https://doi.org/10.14302/issn.2470-5020.jnrt-20-3596

Keywords: Reversible posterior encephalopathy syndrome, vasogenic brain edema, Hypertension,

Received: Oct 20, 2020

Accepted: Oct 26, 2020

Published: Nov 11, 2020

Editor: Sasho Stoleski , Institute of Occupational Health of R. Macedonia, WHO CC and Ga2len CC, Macedonia.



Introduction

Reversible posterior encephalopathy syndrome (RPE) is a clinical and radiological syndrome characterized by an acute or sub-acute onset of symptoms encompassing headache, vomiting, visual disturbances, epileptic seizures and consciousness impairment. This clinical pathology is typically related to the radiological aspect of a vasogenic cerebral edema and most notably in an occipital and parietal topography of the brain hemispheres [1]. Although RPE syndrome, recently described, is rare, it becomes more and more frequent and widespread all over the world thanks to the diagnostic tools performance called Magnetic Resonance Imaging (MRI).

Purpose

This article purports to describe the clinical, radiological and the outcome aspects of RPE syndrome through clinical cases study.

Case Study One (1):

Mr. P.B., a man of 56, suffering from a left sudden hemiparesis within 30 minutes, was admitted to hospital on September 21, 2017. The beginning was marked by a feeling of head emptiness and unusual serious headache during a flight. This headache was followed by gradual paraesthesia of the left hemibody, moving from the vertex to the lower limbs. A left hemiparesis and speech disturbance resulted from paraesthesias. These symptoms decreased about 10 minutes. The plane had landed under an emergency condition and the patient was admitted to stroke emergency unity. There is a need to say that he had no history of vascular pathology before. On test, the result showed that blood pressure was 144/96 mm Hg. Consciousness of the patient was normal with good temporo-spatial orientation. Besides, Neurological test and other tools were normal. The routine biological test was normal too: the blood count, the C-reative Protein (CRP), blood urea, creatinine, ionogram, transaminases and gammaglutamyl transferases were normal. There was no abnomalies in the immunological assessment (antinuclear, anti cardiolipids, anti B2 GP1, circulating anti-body of lupus type, ANCA and native anti DNA). The serologies: Human immunodeficiency virus (HIV), Syphilis, Lyme, viral hepatitis C and B (HVC, HVB) were



negative. The cerebro-spinal fluid (CSF) was normal. A brain MRI (figure displayed а cortical 1a) contrast enhancement in relation with possibly pial leptomeningeal involvement, some hypersignals on Flair sequences of frontal and parietal subcortical white matter. An assessment of pachymeningitis with a thoraco-abdomino-pelvic scanner and an electroencephalogram (EEG) were normal. The cerebral MRI (figure1b) after 8 days had shown a complete regression of the lesions. We noted that the diagnosis of an RPE syndrome facing the serious onset of symptoms, the MRI findings and the complete decrease of the lesions.

Case Study Two (2):

Mrs. A.S., a woman of 56, was admitted to hospital on february 9, 2018 for gradual onset in a three week, confusion, intense and diffuse headache with vomiting and photophobia. She treated the headache in automedication with a non-steroidal anti-inflammatory drug (NSAID, ibuprofen). The symptoms had worsened after 3 weeks with a serious trouble as her environment noted it. She had no story of vascular pathology. The neurological examination noted a neck stiffness, trouble and mutism. On the cardiovascular examination, the blood pressure was of 210/90 mm Hg. The examination of the other organs was normal. The blood count showed a leukocytosis at 12600 / mm³. The serum creatinine, glycemia, thyroid hormones and blood ionogram were normal. The cerebrospinal fluid (CSF) revealed 27cells/mm³ predominantly neutrophilic, with a normal glycorachia and hyperpropteinorachia of 0.6g/l. There was no germ in CSF after the preparations. The initial brain MRI (figure 2a) had shown a range of edema in the left occipital lobe and diffuse enhancement of the leptomeninges. The electroencephalogram (EEG) had shown some slow waves in the left occipital lobe, with no epileptic figure or encephalopathy. The patient had been treated with nimodipine (60 mg every 8 hours) associated with analgesic drugs. The trouble and headache had decreased. The brain MRI (figure 2b) at one (1) month had shown a complete decrease of the germs. The clinical and imagery findings fell on diagnosis of RPE syndrome.





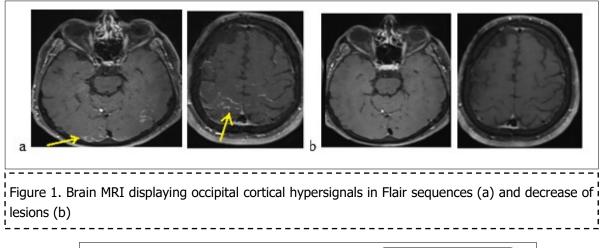

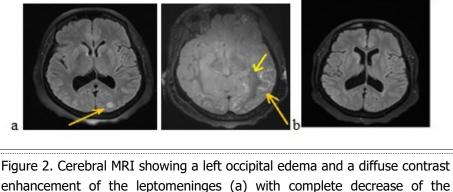

Case Study Three (3):

A 31-year-old pregnant woman was admitted to hospital because of headaches, vomiting and rotational dizziness on December 29, 2017. A series of headache followed by vomiting and dizziness began at 33 weeks of pregnancy (a month before her admission). We noticed that the blood pressure reached 150 / 90mmHg. She was treated with oral nicardipine for one month. The delivery took place without postpartum complications. She had been treated with bromocriptine for breast congestion. Three days after delivery, she had thunderclap posterior headache, nausea chills with asthenia without fever, polyuria and polydipsia. The manifestation of the headache was 9.5 / 10 on the Visual analogical Scale. In her medical history, she underwent a surgery of an ovarian cyst and a left temporal arachnoid cyst in 2007. She is an active smoker at 15 boxes-years. The neurological and other physical examinations were normal. The routine biological, metabolic, infectious and immunological check-up was normal. The MRI had displayed a

lesions after treatment (b)

subarachnoid hemorrhage associated with hypersignals on Flair sequences of bilateral hemispherical cortex, on the central gray nuclei and the cerebellar hemispheres. The Angiography had not shown any stenosis. The MRI (figure 3a) had displayed on diffusion sequences, two punctiform infarction of right putamen and caudate nuclei. The apparent diffusion coefficient was high for the other bi-frontal lesions. All these findings led us to with RPE complicated conlude syndrome bv subarachnoid hemorrhage and cerebral ischemia. The patient had been treated with decreasing dose of nimodipine for three months. At 6 weeks of progress, the neurological examination was normal. The Brain MRI (figure 3b) displayed a complete decrease of the flair hyper signals from the basal ganglia and the cortex. The outcome was good.

Case Study Four (4):

An old man of 74 called J. R. was admitted to hospital on January 26, 2018 for generalized tonic-clonic seizures. The symptoms began 2 weeks before his





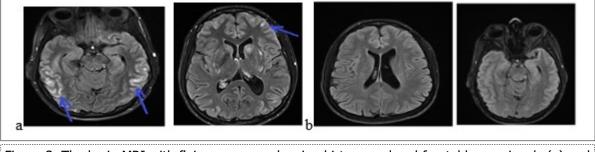

Figure 3. The brain MRI with flair sequences showing bi-temporal and frontal hyper signals (a) and a complete decrease of lesions after treatment (b).

admission by abdominal pain, vomiting, diarrhea without fever. They were followed by generalized tonic-clonic seizures. According to his medical history, he suffers from high blood pressure, non-insulin-dependent diabetes, chronic obstructive pulmonary disease (COPD), moderate renal failure on a single kidney. He underwent a left nephrectomy for a papillary urothelial tumor, a right upper pulmonary lobectomy for the removal of bronchial а adenocarcinoma. He has been treated with Gemcitabine (Gemzar) and by Fluorine uracil (Folfox) for a pancreatic adenocarcinoma. He also has 3 adrenal nodules. The physical examination noted drowsiness but the patient was reactive to minor stimuli with a Glasgow score of 13/15, a flaccid right hemiplegia. We noted that there was not a neck thifness. Besides, the blood pressure was 210/95 mm Hg and the heart rhythm was regular without heart murmur or additional noises. The rest of the physical examination was normal. The biological check-up had shown a creatinine level at 203 micromol/l with a clearance at 29.9 ml/min, a hyperkalaemia at 6 mmol/l and a hypercalcemia at 2.62 mmol/l. The CSF study had shown a hyperproteinorachy at 0.940g / I, a glycorachy at 5.6 g/l, the CSF count cell displayed 6 cells/mm3 without germ. The brain MRI (figure 4a) had displayed on flair sequences, diffuse and symmetrical hyper signals of the sub-cortical white matter of the temporal, occipital, frontal lobe and the cerebellum. These radiological findings evoked a RPE syndrome. The treatment included hyperhydration and an anti-epileptic drug. The outcome was noticeable with the decrease of symptoms. We relied on the diagnosis of RPE syndrome. The brain MRI checking-up (figure 4b) at 40 days was displaying a complete decrease of the lesions.

Discussion

We have noticed that the ratio of our study was of two (2) women over two (2) men. Some studies have highlighted woman predominance in this pathology. This woman dominance could be clarified by a disruption in brain self-regulation owing to hormonal factors in women. According to RPE, victims are often young adult subjects [2]. Patients manifested comorbidities or promoting factors or high blood pressure that lead to cerebrovascular endothelial damage. The high blood pressure, medication, and kidney failure are the most common co-morbidities [3]. Symptoms were largely dominated by unusual headaches. These headaches were sometimes associated with consciousness impairment. The seizures were focal or generalized, often associated with headache and visual disturbances [4]. These are very often the most common warning signs of RPE syndrome. The focal neurological symptoms, especially motor and sensory are unusual. An increased blood pressure was the main factor often involved but the presence of high blood pressure is not an absolute condition for the PRE syndrome [5]. This event confirms the hypothesis that endothelial damage is partialy responsible for vasogenic edema associated with an increased vascular sensitivity to vasopressive agents. The imagery findings of RPE are bilateral and symmetrical, typically localized in the white matter and predominant in the occipital, parietal and the posterior regions of temporal lobes. Unilateral atypical localizations or in anterior area have been described [6].

This topography affects the occipital, temporal and parietal lobes. The most often atypical frontal locations are described. The location is sometimes





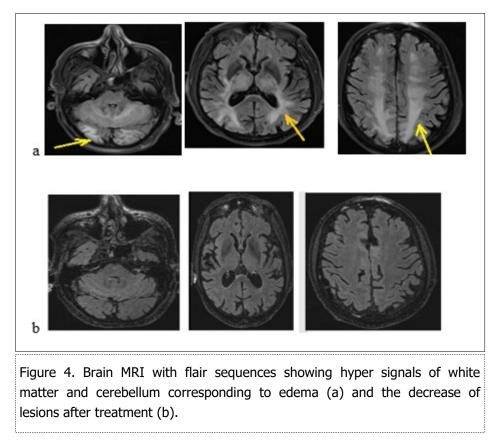

sub-tensorial, affecting the cerebellum and sometimes the brainstem. In most cases, the standard immunological and biological check-up is normal in young subjects. The liver disorders are seldom. The rare cases of disorders influence kidney and ionogram [7]. Some differential elements in the diagnosis of RPE often call for a lumbar puncture, but the cerebrospinal fluid (CSF) is often normal [8]. The treatment of RPE syndrome is symptomatic and etiological especially with an anti-hypertensive treatment and the correction of factors. Some complications can be promoting associated with lesions of RPE syndrome. These complications are dominated by cerebral ischemia by vasospasm, parenchymal or arachnoid hemorrhages and reversible vasoconstriction syndrome (RVCS) [9]. These complications lead to a poor outcome of RPE syndrome in most cases. The complications noted with our patients are similar and dominated by brain hemorrhage. The complete decrease of the clinical symptoms and imagery findings is the rule, due to the reversibility of the lesions. The brain damage decreases in an average of three months, sometimes taking up to a year. The death can occur because of

complications-related RPE syndrome [10]. The recovery cases with sequella are possible, most often due to cerebral ischemia and recurrences.

Conclusion

The pathophysiological mechanism of RPE syndrome remains unknown. However, the loss of cerebral vascular self-regulation and the occurrence of endothelial cell damage are the main targeted mecanism. High blood pressure, renal failure and drugs (anti-depressants, NSAIDs, immunosuppressants) are the most etiological factors. The symptoms are dominated by unusual headaches of several topography, seizures and focal neurological deficit. The diagnosis is based on clinical arguments and brain MRI. The main location is posterior. However, atypical topography in anterior and subtentorial are possible. The clinical outcome was good with all the patients in our study, no recurrence was noted.

Acknowledgements

Not applicable

Funding

Not applicable





Conflict of Interests

The authors state that they have no conflicts of interest with this article

Ethics Approval and Consent to Participate

Not applicable

Informed Consent

Not applicable

Authors' Contributions

Each author contributed to the conception, analysis, and interpretation of data; have drafted the work and revised it. All authors have approved the submitted version

Availability of Data and Materials

All data in this article are available at Henri-Mondor Hospital, Neurology Department, 51 avenue du Maréchal de Lattre de Tassigny, 94000 Créteil – Paris – France.

References

- Fugate JE, Claassen DO, Cloft HJ, Kallmes DF, Kozak OS, Rabinstein AA. Posterior reversible encephalopathy syndrome: associated clinical and radiologic findings. Mayo Clin Proc. 2010; 85(5): 427–432.
- Araqi-Houssaini A, Salmi S, Moussaid I, Guennoun MA, Elyoussoufi S, Miguil M, et al. :Syndrome d'encéphalopathie postérieure réversible et éclampsie: étude descriptive de 13 cas au Maroc. Rev Neurol (Paris) 2011;167 (11): 812-9.
- Alhilali LM, Reynolds AR, Fakhran S. A multi-disciplinary model of risk factors for fatal outcome in posterior reversible encephalopathy syndrome. *J Neurol Sci.* 2014. 347: 59–65.
- Kastrup O, Gerwig M, Frings M, Diener HC. Posterior reversible encephalopathy syndrome (PRES): electroencephalographic findings and seizure patterns. J Neurol. 2012; 259(7): 1383–1389.
- Legriel S, Pico F, Bruneel F, Troché G, Bedos J-P: Des pathologies encéphaliques à connaître Syndrome d'encéphalopathie postérieure réversible. Réanimation. 2011; 20 (S2): 368-78.

- Hugonnet E, Da Ines D, Boby H, Claise B, Petitcolin V, Lannareix V et al. Posterior reversible encephalopathy syndrome (PRES): features on CT and MR imaging. Diagn Interv Imaging. 2013; 94 (1): 45–52.
- Ergun T. Lakadamyali H, Yilmaz A. Recurrent posterior reversible encephalopathy in a hypertensive patient with end-stage renal disease. Diagn Interv Radiol. 2008; 14 : 182-
- Neeb L, Hoekstra J, Endres M, Siegerink B, Siebert E, Liman TG. Spectrum of cerebral spinal fluid findings in patients with posterior reversible encephalopathy syndrome. J Neurol. 2016 ; 263(1): 30–34.
- Hefzy HM, Bartynski WS, Boardman JF, Lacomis D. Hemorrhage in Posterior Reversible Encephalopathy Syndrome: Imaging and Clinical Features. Am J Neuroradiol 2009; 30 (7): 1371-9.
- Liman TG, Bohner G, Heuschmann PU, Endres M, Siebert E. The clinical and radiological spectrum of posterior reversible encephalopathy syndrome: the retrospective Berlin PRES study. J Neurol. 2012 ; 259(1): 155–164.